Indonesian Journal of Tropical and Infectious Disease

Vol. 3. No. 1 January-March 2012

Literature Review

THE UVEITIS – PERIODONTAL DISEASE CONNECTION IN PREGNANCY: CONTROVERSY BETWEEN MYTH AND REALITY

Widyawati Sutedjo¹, Chiquita Prahasanthi¹, Daniel Haryono Utomo²

¹ Department of Periodontology, Airlangga University ² Dental Clinic Faculty of Dentistry, Airlangga University

ABSTRACT

Background: Recently, It had been recognized that oral infection, especially periodontal disease are potential contributing factors to a variety of systemic diseases, such as cardiovascular and cerebrovascular diseases, pregnancy problem, diabetes mellitus type 2, etc. However, the adverse effect of periodontal disease toward uveitis still not clearly understood especially if happens during pregnancy. Interestingly, in Indonesia, there is still a myth that pregnant women should not get any dental treatment, therefore, it may deteriorate periodontal disease during pregnancy. **Purpose:** to explain the possible connection between periodontal disease and uveitis and increase the awareness of these problems during pregnancy that could be understood by doctor and laymen. **Reviews:** literatures revealed that dental infection can caused uveitis via metastatic spread of toxin and inflammatory mediators. Additionaly, more recent investigation reported that the neural system may also stimulated by oral infection. In the orofacial regions there's trigeminal nerve complex that also related to the orbital region, thus may also involved in the uveitis pathogenesis. The effects of periodonto pathogens toxins toward immunocompetent cell and nerves had also been reported by researcher. Moreover, pregnant women are more susceptible to uveitis, periodontal disease may exacerbate the symptoms especially in pregnancy. **Conclusion:** in woman who susceptible to uveitis, periodontal disease may exacerbate the symptoms especially in pregnancy. Therefore simple explanation about connection of oral infection-systemic diseases especially in pregnancy should be widespread among Indonesian people.

Key words: periodontal disease, uveitis connection, Indonesian, myth

INTRODUCTION

In recent years there has been a reawakening of the dangers of oral infections and their potential disastrous effects on systemic health. Gingivitis and periodontitis is the potential sources of this oral infection. In modern dentistry by performing a treatment called scalling root planning, curretage or Assisted Drainage Treatment (ADT) must surely be one of the prime candidates for this reassessment. As dentists we are indoctrinated that it is better to keep the oral hygiene to prevent from any other diseases by teaching how to keep the oral hygiene.

Historically, periodontal disease was regarded as an infection caused by bacterial species that colonize the periodontal pocket. Microbial products trigger the release of proinflammatory cytokines and host derived enzymes, the excessive and/or dysregulated production may results in tissue breakdown. The impact of microbial products such as lipopolysaccharide (LPS) on induction of immune responses, toll like receptor (TLR) signaling and cytokine networks is crucial to inflammatory changes that develop in the tissues. Elevated levels of tissue-destructive enzymes such as matrix metalloproteinase's (MMPs) and proinflammatory cytokines can be detected in the gingival crevicular fluid (GCF) and saliva of patients with periodontitis. The pathogenic inflammatory mechanisms may lead to the development and progression of disease.¹

A possible correlation of focal infection with uveitis could be predicted regarding to an object observation of a phenomenon that related to the uveitissymptoms. Periodontal treatment that had been conducted to a patient suffered from symptoms uveitis was able to relief all of the symptoms.

A 30 year old female patient come to the clinic. She is a housewife and suffered from several symptoms such as headache, neck pain and spasm, eye redness; blurring of vision; watery; pain and sensitivity to light. The illnesses started 1 year earlier and the treatment and medications had already been conducted by general practitioner and ophthalmologist. Her doctor said that she got the uveitis.

There were a lot of prescribed drugs such as, Medison (corticosteroid) and Sandimun (corticosteroid). But she is not getting better and she come to the dentist. From physical examination, despite her moonface (because of the usage of corticosteroid long term), extra oral were normal, intra orally there were a lot of calculus deposits and gingivitis noted in all regions. Probing revealed that deep periodontal pockets (5 mm) existed in left and right posterior teeth maxilla and right posterior teeth mandible especially over M1 and M2. No caries was found.

Periodontal treatment in several literatures were able to reduce or eliminate several symptoms such as headache, sinusitis, fatigue, muscle pain or spasms.^{2,3,4} The same result also occurred in this patient, who had no more headache, redness of the eye, blurring of vision and everything were normal again.

The purpose of this article review is to reveal the possibility of the periodontal disease involvement in the etiopathogenesis of Uveitis, based on the remarkable result of periodontal treatment to a patient suffered from uveitis. However, further researches should be done to support the validity of this successful clinical evidence-based case treatment.

LITERATURE REVIEWS

What is uveitis? Uveitis is an inflammation of the uveal tract, The middle layer between the sclera and the retina is called the uvea. The uvea contains many of the blood vessels which nourish the eye. Inflammation of the uvea can affect the cornea, the retina, the sclera, and other vital parts of the eye. Uveitis can also be related to diseases in other parts of the body, such as arthritis or may be caused by infectious agents (e.g., *Pneumocystis carinii*), may be idiopathic (e.g., sarcoidosis), or may be autoimmune in origin (sympathetic ophthalmia).⁵

The Symptoms of Uveitis include light sensitivity, blurring of vision, pain, redness of the eye and headache. ⁵Nevertheless, there are several theories related to the etiopathogenesis of headache, such as the increase of proinflammatory cytokines level,^{6,7,8} NO⁶ involvement of the trigeminal nerve (V2) associated with the sphenopalatine ganglion (SPG)^{9,10} and the "neurogenic switching" mechanism.¹¹

Systemic Effects of Periodontal Disease. In abundant literatures reported the effect of periodontal diseases to

systemic diseases such as cerebrovascular, cardiovascular diseases, diabetes mellitus type 2, etc. Several researchers also revealed the effect of periodontopathic bacteria part i.e. lipopolysaccharides, fimbriae, whole bacteria to systemic condition including allergy. According to a research by Utomo in 2009, by injection LPS_{1435/1450} Porphyromonas gingivalis (Pg LPS_{1435/1450}) with low dosage on a gingival sulcus maxillawistar rat. On the 14th day, had found the increases of mRNA SP and CGRP in the bronkus.¹² Moreover on the research by Abd El-Aleem et al., 2004 who injected Salmonella typhimurium intragingival on the papil interdental between first and second molars of wistar rat mandible. On examination with the hybridizatio in situ on days 3, 7 and 10 found an increase level of SP and CGRP mRNA in various branches of the n. Trigeminal, namely n. Mandible, n. Maxilla and n. ophthalmicus. In the study of LPS used and injected in the upper jaw Pg LPS_{1435/1450}.¹³ And it is possible that periodontal disease can cause uveitis.

Host immune response and periodontal disease is a common, complex, inflammatory disease characterized by the destruction of tooth-supporting soft and hard tissues of the periodontium, including alveolar bone and periodontal ligament (PDL). Although the inflammation is initiated by bacteria, the tissue breakdown events that lead to the clinical signs of disease result from the host inflammatory response that develops to combat the challenge presented by the subgingival biofilm.¹

DISCUSSION

Researches done by Li et al. revealed the possibility of the relationship between oral focal infection and non-oral diseases. Metastatic spread of infection from oral cavity which may be done in several ways were shown in Table 1 (Li et al, 2000).¹⁴

One of the systemic effects of infection is sickness behavior; it refers to the coordinated set of behavioral changes that develop in sick individuals during an infection. At the molecular level, these changes are due to the effects of local proinflammatory cytokines such as interleukin- 1β (IL- 1β) and tumor necrosis factor- α (TNF- α) which may also affected the brain if produced in sufficient concentration.^{16,17}

The cytokine-induced sickness behavior symptoms such as fatigue, malaise, headache, sleep disturbances, inability to concentrate and other symptoms are due to the brain action of pro-inflammatory cytokines^{7,17} and nitric oxide (NO)which is produced by inflammation and infection.⁶ In addition, CFS is closely related with cytokine-induced sickness behavior.^{16,17}

There is a possibility that Uveitis also related to cytokine-induced behavior. Bacterial endotoxins (lipopolysaccharides, LPS) are part of outer cell wall of Gram-negative bacteria. Lipopolysaccharide challenge upregulates the expression of endothelial cells adhesion

Pathway for oral infection	Possible nonoral disease
Metastatic infection from oral cavity via transient bacteremia	Subacute infective endocarditis, acute bacterial myocarditis, brain abscess, cavernous sinus thrombosis, sinusitis, lung abscess/infection, Ludwig's angina, orbital cellulitis, skin ulcer, osteomyelitis, prosthetic joint infection
Metastatic injury from circulation of oral microbial toxins	Cerebral infarction, acute myocardial infarction, abnormal pregnancy outcome, persistent pyrexia, idiopathic trigeminal neuralgia, toxic shock syndrome, systemic granulocytic cell defect, chronic meningitis
Metastatic inflammation caused by immunological injury from oral organism	Behcet's syndrome, chronic urticaria, uveitis, inflammatory bowel disease, Crohn's disease

(Adapted from Li et al., 2000¹⁴)

molecules-1 and stimulate the release of high levels proinflammatory mediators by macrophages or monocytes such as IL-1 β , IL-6, TNF- α , prostaglandin E2 (PGE2)^{14,18} and NO.¹⁸ Other effects are mast cell degranulation¹⁹ and indirectly stimulate afferent nerve endings.²⁰

In order to recognize the effect of stress to immune response, the study of psychoneuroimmunology should also be understood.²¹ Stress consisted of stress perception and stress response.²² Stress, mediated by CNS, activates the hypothalamic-pituitary-adrenal axis (HPA-axis) and increases the cortisol secretion.^{16,21,23} At the same time, stress also activates the sympathetic-adrenal medullary axis (SAM-axis) to produce more catecholamines (noradrenalin and adrenalin).²¹ Upon stressful condition, high-stress perception individuals also produce IL-1 β , TNF- α and IL-6 that significantly higher compared to low-perception individuals.²⁴

Pro-inflammatory cytokines are also capable of stimulating glucorticoid synthesis through the HPA axis.^{16,21,23} Interleukin-6 which is also elevated by stress and adrenaline²⁵ is a potential stimulator of HPA axis resulting in cortisol secretion to help control the inflammation.¹⁶ Unfortunately, high cortisol level depresses immune function.²¹

In this patient who had Uveitis, the stress in his work was suspected as the main trigger of the existing symptoms. Stress impaired body defense reaction to local infection. Altered mood and emotional condition may be involved in the periodontal disease, stress is suggested to affect periodontal health by increasing thelevel IL-1 β , TNF- α and IL-6.²⁵

As a consequence of unsuccessful elimination of oral focal infection, in this case periodontal infection, may perpetuate the systemic infection and the cytokine induced-sickness behavior did not come to an end. These never ending sickness behavior may be related to the debilitating symptoms.¹⁶

Oral inflammation may propagate to distant targets could be through the interplay of immunogenic and neurogenic inflammation.²⁰ Interplay between immunogenic and neurogenic inflammation is termed "neurogenic switching".^{9,26}

Immunogenic inflammation may initiated by mast cell degranulation which induced by antigens, bacteria, proteoglycans, LPS, neuropeptides (i.e. substance P, SP), chemokines, calcium ionophores and physical factors.²⁷ Degranulated mast cells release histamine and tryptase which may stimulate neurogenic inflammation by binding to a protease activated receptor (PAR) in afferent nerve fibers.²⁰

Additionally, pro-inflammatory cytokines and NO released by LPS-induced macrophage or monocytes, and bradykinin from damaged tissue are able to stimulate neuropeptides release from local afferent sensory fibers in the periodontal tissue. Stimulated nerve fibers release neuropeptides i.e SP, calcitonin gene-related peptide (CGRP), vasoactive intestinal peptides (VIP) and neuropeptide Y (NPY).²⁰

There was a plausible explanation regarding to the instant disappearing of the symptoms which related to the oozed blood that occurred during the periodontal treatment. It was supposed to be an assisted drainage to the existing pro-inflammatory mediators (cytokines, PGE2, bradykinin, NO) in the periodontal disease which then may immediately "cut off" the neurogenic switching mechanism.⁴

There are several theories related to the etiopathogenesis of headache, such as the increase of pro-inflammatory cytokines level,^{6,7,8} NO⁶; involvement of the trigeminal nerve (V2) associated with the sphenopalatine ganglion (SPG)^{9,10} and the "neurogenic switching" mechanism.¹¹

Headache symptoms in this case which accompanied by neck pain or spasm suffered by the patient according to several literatures are diagnosed as migraine.^{28,29} Activated primary afferent neurons of trigeminal nerve sends impulses via trigeminus nucleus caudalis which acts as sensory relay center. Neck pain may resulted from the excitation of trigeminus nucleus caudalis which may extend to dorsal horn for stimulation of C2, C3 and C4.²⁸

Periodontal ligament in the maxilla is also innervated by V2. Stimulated C fibers from maxillary periodontal ligaments (V2) may antidromically release SP and CGRP, this mechanism is proposed to be the etiology of sinusitis and migraine.^{9,10} Therefore, through the neurogenic switching mechanism²⁰, periodontal inflammation may also directly affects sinus inflammation (mucosa and artery) through the neuropeptides release of SP and CGRP by afferent nerve of nasal mucosa via the sphenopalatine ganglion.⁹ The trigeminovascular reflex, which is related to intracranial arterial vasodilatation due to increase NO concentration or inflammation is a normal mechanism. Neurons of the first division of trigeminal nerve (V1) reported this condition to the trigeminal sensory nucleus. However, in certain individuals with elevated sympathetic tone or pre-sensitized afferent nerves may trigger headache.⁹

CONCLUSIONS

Periodontal disease is the source of LPS, proinflammatory mediators¹⁴ including PGE2, NO and bradykinin¹⁸ that were able to lower pain threshold of the afferent nerve fibers of the trigeminal nerve³⁰ (figure 1). The release of Gingipains R, a proteolytic enzyme from P gingivalis which triggers decreased of blood flow, especially in micr ovasculatures, Gingipains R in the bloodstream can active factor IX, factor X, prothrombin, and C reactive protein, thus promoting a thrombotic tendency through the release of thrombin, subsequent platelet aggregation, conversion of fibrinogen to fibrin and intravascular clot formation.¹⁴ Visual disturbances such as blurred vision and posterior uveitis,¹⁴ may be induced by proinflammatory cytokines or LPS originated from the periodontal infection via the blood stream.¹⁴ Another possibility is by neurogenic switchig mechanism related to afferent nerves of V I (ophthalmic

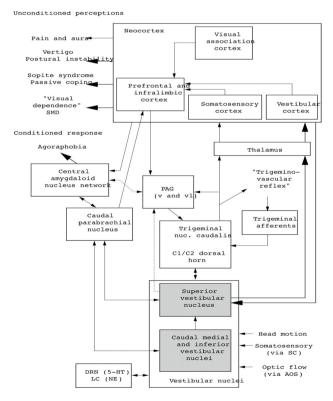

Figure 1. Pathogenetic model for uveitis and the relationship with periodontal disease (adapted from Furman et al., 2005).

division of trigeminal nerve).^{33,34} Palpitation may be caused by noradrenaline or adrenaline, released in the state of stress to stimulate the body defense system, especially increase of heart rate and force heart contraction.³⁵

The instant relief of headache, improve of eyesight and other symptoms after scaling procedures may be caused by decreasing of the "neurogenic switching" mechanism. The oozed blood during scaling should contain pro-inflammatory mediators, bacteria and LPS which may directly "cut off" the "neurogenic switching" mechanism.⁴

Gradual remission of pain and spasm in muscles should be caused from the diminish of hyperalgesia and sensitization of afferent nerve fibers which formerly caused by high concentration of PGE2, bradykinin and NO.

This review article base on an evidence based case of patient suffered from uveitis according to the patient's medical history and examined by a dental practitioner. Further studies with the true uveitis should be done in collaboration with competent medical practitioners and comprehensive medical diagnostic procedures.

Based on the remarkable result of the periodontal treatment and supported by literature reviews in case reported, it is concluded that a correlation oral focal infection, especially periodontal disease with uveitis symptoms should be exist. Further investigation should be done about the etiopathogenesis of periodontal – systemic related illnesses and increase the multidisciplinary approach in the scope of dentistry and general medicine to explore new interrelated cases.

REFERENCES

- Preshaw P. Etiologi of Periodontal Diseases. In: Newman MG, Takei HH, Klokkevold PR, Carranza FA, editors. Clinical Periodontology. 11thed. St. Louis: Saunders, 2012: 193.
- Utomo H. Elimination of oral focal infection: a new solution in chronic fatigue syndrome management? Majalah Kedokteran Gigi Surabaya; 2005: 38(4): 169–72.
- Utomo H and Prahasanti C. Periodontal disease in headache and menstrual pains.Lustrum FKG Universitas Gadjah Mada; 2005: 14: 101–6.
- Utomo H. Sensitization of The sphenopalatine ganglion by periodontal inflammation: a possible etiology for headache and sinusitis in children. Majalah Kedokteran Gigi FKG Universitas Airlangga; 2006: 39(2): 63–7.
- Goldstein DA, Pyatetsky D, Tessler HH. Classification, symptoms, and signs of uveitis. In: Tasman W, Jaeger EA, eds. *Duane's Ophthalmology*. 15th ed. Philadelphia, Pa: Lippincott Williams & Wilkins; 2009: chap 32.
- Stirparo G, Zicari A, Favilla M, Lipari M and Martelletti P. Linked activation of nitric oxide synthase and cyclooxygenase in peripheral monocytes of asymptomatic migraine without aura patients. *Cephalalgia*;2000: 20(2): 100–6.
- Dantzer R. Cytokine-induced sickness behavior: where do we stand? Brain Behaviour and Immunity;2001: 15: 7–24.
- Jeong HJ, Hong SH and Nam YC. Effect of acupuncture in inflammatory cytokine production in patients with chronic headache. *American Journal of ChineseMedicine*; 2003: 31(6): 945–54.
- Boyd JP. Pathophysiology of migraine: and rationale for a targeted approach of prevention. Available on line at URL <u>http://www. drjimboyd.com</u>. Accessed, Sept, 25, 2011.
- Okeson JP. Bell's Orofacial Pain. 6th ed. Carol Stream. Quintessence Pub. 2005. p. 52–3.

- Cady RK and Schreiber CP. Sinus headache or migraine. *Neurology*; 2002: 58; S10–4.
- 12. Utomo H.Immunoneuromodulatory Mechanism of the "Assisted Drainage" Therapy Towards Allergic Reaction of Rat Induced by Lipopolysacharide from Porphyromonas Gingivalis. Experimental Study in rat subjects. Dissertation. Postgraduate Program Airlangga University. Surabaya. 2009: p. 218–9.
- Abd El-Aleem SA, Begonia M, Aza M and Donaldson LF. Sensory Neuropeptide mRNA Up-Regulation is Bilateral in Periodontitis in the Rat: a Possible Neurogenic Component to Symmetrical Periodontal Disease. Eur J Neurosci; 2004: 19: 650–9.
- Li XJ, Kolltveit KM, Tronstad L and Olsen I. Systemic diseases caused by oral infection. *Clinical Microbiological Reviews*. 2000: 13(4): 547–58.
- Newman MG. The Normal Periodontium. In: Newman MG, Takei HH, Klokkevold PR, Carranza FA, editors. Clinical Periodontology. 11thed. St. Louis: Saunders, 2012: 11.
- Licinio J and Frost P (2000). The neuroimmune-endocrine axis: pathophysiological implications for the central nervous system cytokines and hypothalamus-pituitary-adrenal hormone dynamics. *Brazillian Journal of Medical and Biological Research* 33: 1141– 8.
- Kiecolt-Glaser JK and Glaser R. Depression and immune function: central pathways to morbidity and mortality. *Journal of Psychosomatic Research*, 2002; 53: 873–76.
- Madianos PN, Bobetsis YA and Kinane DF. Generation of inflammatory stimuli: how bacteria set up inflammatory responses in the gingiva. *Journal of Clinical Periodontolology*. 2005; 32(S6): 57–71
- Supajatura V, Ushio H, Nakao A, Akira S, Okumura K, Ra C and Ogawa H (2002). Differential responses of mast cell Toll-like receptors 2 and 4 in allergy and innate immunity. *Journal of Clinical Investigation* 109: 1351–9.
- Lundy W and Linden R. Neuropeptides and neurogenic mechanism in oral and periodontal inflammation. *Critical Review of Oral Biology* and Medicine; 2004 15(2): 82–98.
- 21. Padgett DA and Glaser R. How stress influence the immune response. *Trends in Immunology; 2003:* 24: 444–8
- 22. Putra ST and Asnar ES. Perkembangan konsep stres dan penggunaannya dalam paradigma psikoneuroimunologi. In: *Psikoneuroimunologi Kedokteran* 1st ed. Ed Putra, S.T. Surabaya. GRAMIK. (in Indonesian language). 2005. p.12

- Roitt IM and Delves PJ (2001). Essential immunology. 10th ed.. London. Blackwell Science. pp 214–216
- Kamma JJ, Giannopoulou C, Vasdekis VDS and Mombelli A (2004). Cytokine profile in gingival crevicular fluid of aggressive periodontitis: influence of smoking and stress. *Journal Clinical Periodontology*. 31: 894–902.
- Shapira L, Wilensky A and Kinane DF (2005). Effect of genetic variability on the inflammatory response to periodontal infection. *Journal of Clinical Periodontology* 32 (S6): 72–86
- Meggs WJ. Neurogenic Switching: A Hypothesis for a Mechanism for Shifting The Site of Inflammation in Allergy and Chemical Sensitivity. Environ Health Perspect 1997; 105: S2 1–10
- 27. Walsh LJ (2003). Mast cells and oral inflammation. *Critical Reviews* of Oral Biology andlMedicine 14(3): 188–98.
- Green MW. Diagnosing and treating migraine: low tech diagnosis, high-tech treatment. Available online at URL: http://www.ama-assn. org/ama1/pub/upload/mm/31/24pres-green.pdf Accesed September 26, 2011.
- 29. Unger J, Cady RK and Farmer-Cady K (2005). Understanding migraine: pathophysiology and presentation. Available online at URL <u>http://www.femalepatient.com</u>. Accessed September 25, 2011
- Kidd BL and Urban LA (2001). Mechanisms of inflammatory pain. British Journal of Anaesthesia, 87(1): 3–11
- 31. Klinghardt DK. The Sphenopalatine ganglion (SPG) and environmental sensitivity. Lecture on 23rd Annual International Symposium on Man and his Environment. June 9-12, 2005. Dallas Texas. Available online at URL <u>http://www.naturaltherapy.com</u>. Accessed September 26, 2011
- White G and de Paolis M (2005). Uveitis. Available online at URL. <u>http://www.AllAboutVision.com</u>. Accessed September 27, 2011
- Herndon M. Uveitic Glaucoma. Available online at URL <u>http://www.emedicine.co./opht/INTRAOCULAR_PRESSURE.htm</u>. Accessed September 26, 2011.
- 34. Yang P, de Vos AF and Kijlstra A (1998). Interferon gamma immunoreactivity in iris nerve fibres during endotoxin induced uveitis in the rat. *British Journal ofOphthalmology* 82: 695–9.
- 35. Sherwood L (2005). Fundamentals of physiology: a human perspective.3rd ed. Belmont. Thomson Brooks/Cole. p. 133–5.
- Weigand LA, Myers AC, Meeker S, Undem BJ. Mast Cell-Cholinergic Nerve Interaction in Mouse Airway. J Physiol 2009; 587(13): 3355–62