

Calvarial hemangioma causing seizure disorder: A case report with review of literature

Okezie Obasi Kanu¹, Omotayo A. Ojo¹, Olufemi Bankole¹,
Abimbola Olaniran¹, Charles Anunobi², Sarajudeen Oladele Arigbabu¹

¹Neurosurgery Division, Department of Surgery

²Department of Pathology

Lagos University Teaching Hospital, Surulere, Lagos State, Nigeria

Abstract

Calvarial hemangiomas are rare benign tumours of the skull bone for which seizure as a presentation is unusual; neurological deficits are uncommon.

We report a case of cavernous hemangioma of the parietal bone causing seizure disorder in a 47 year old man. The tumor was removed enbloc with satisfactory methylmethacrylate cranioplasty. Pathological examination confirmed the diagnosis. Patient received short course of antiepileptic drugs with satisfactory recovery. This case demonstrates that seizure disorder can occur in Calvarial haemangiomas as a rare complication. A review of relevant literature is included herein.

Keywords: cavernous hemangioma, calvarium, epilepsy, seizure disorder

Introduction

Intraosseous cavernous haemangiomas are rare benign tumors that constitute 0.7% to 1% of all bone tumors. They are commonly seen along the vertebral column especially in the thoracic spine (1, 2, 27). Calvarial cavernous haemangioma is very rare, constituting about 0.2% of all benign neoplasms of the skull (19, 23).

Hemangiomas arise from the intrinsic vasculature of the bone, and in the skull, the diploe. Neurological deficit from calvarial haemangiomas is not common and seizure disorder from calvarial hemangioma is rare (19). The authors present a case of calvarial haemangioma of the parietal bone causing seizure disorder.

Case Report

A 47 year old male teacher was seen in 2007 on account of right-sided parietal swelling of 5 months duration. Swelling gradually increased in size and became painful 2 months prior to presentation. Pain was dull in nature, non-radiating, relieved by analgesic but no known aggravating factor. No history of trauma to the head and no similar swellings in other parts of the body. The patient had two episodes of left-sided partial seizures with secondary generalization a week prior to presentation with associated post-ictal sleep. There was no fever or history suggestive of thyrotoxicosis.

Examination revealed a swelling over the Right parietal prominence measuring $\approx 4\text{cm} \times 4\text{cm}$, tender but not differentially warm. It had bony hard consistency, appeared to be in continuity with the bone and was not attached to the overlying skin.

Emptying sign was negative and there was no bruit. There were no enlarged peripheral lymph nodes, and no other abnormal findings on general and neurologic examination.

Skull x-ray showed a well circumscribed radiolucent lesion in Right parietal bone with a sclerotic rim (Figure 1 A, B). CT scan of the brain revealed a mixed density lesion on the right parietal bone and discontinuity of the cortical surface on the outer table of the skull in the lytic portion of the tumor (Figure 1 C-E).

A right parietal craniectomy was performed with excision of a rim of normal bone.

Findings at surgery included a fleshy well circumscribed tumour of the bone, expansile in nature and vascular, compressing on the dura but not attached to it. Surrounding bone was thickened in the parietotemporal region. Tumour was not attached to overlying skin (Figure 2 B - D). Cranioplasty was performed with methylmethacrylate.

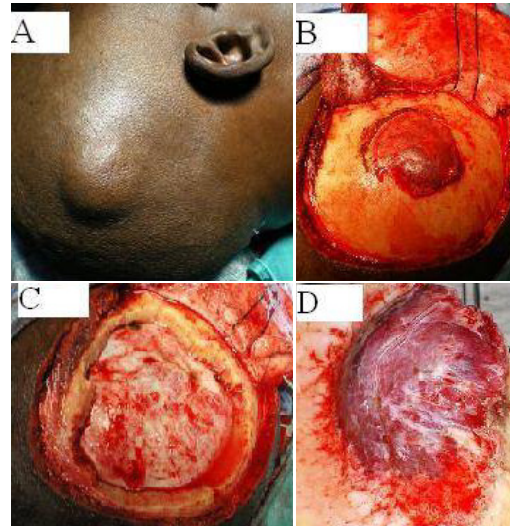

Figure 2 Perioperative images of the lesion as described in the text. The resultant bony defect (C) was replaced with methylmethacrylate.

Histological section showed interconnecting trabeculae of bone within which are numerous dilated large caliber thin walled blood vessels lined by flat endothelial cells. Few of these vascular channels showed branching. Features are consistent with cavernous haemangioma.

Anti-epileptic drugs (Epanutin, Pfizer Pharmaceuticals) was continued in the post-operative period and discontinued after one year seizure-free period.

Patient has remained neurologically intact.

Discussion

Intraosseous Hemangiomas occur in patients of all ages with a peak incidence about the 4th decade (7, 12, 13, 27). They are commoner in females than males (4, 7, 16, 27).

Haemangiomas are slow-growing and as such takes months to years before symptoms manifest (3). Depending on location, signs and symptoms vary, but neurological deficits due to intracranial

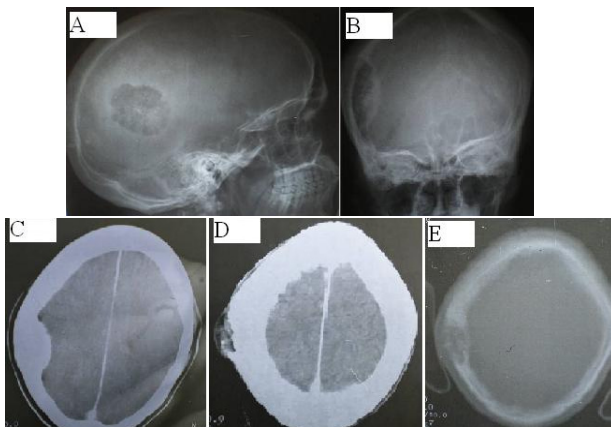

Figure 1 Radiological features of the lesion; **A-B** show web-like trabecular pattern or sunburst appearance on skull radiograph. **C-E**: CT images showing expansile bony lesion with compression of the underlying brain (**C-D**) and erosion of both outer and inner tables of the skull (**E**)

expansion is rare (19). Common clinical features include pain and bony deformity with occasional pathological fractures (20, 26). Lesions in the temporal region may cause facial nerve paralysis, hearing loss or vestibular symptoms (9, 11, 16, 21). Seizure disorder as seen in our patient is an uncommon manifestation of calvarial haemangiomas. To the best of our knowledge and available literature, this is the first recorded case of calvarial haemangioma causing seizure disorder. Haemangiomas of the maxillary and mandibular regions cause excessive bleeding during surgery or tooth extraction (23). Loss of vision, pain and proptosis are seen in lesions involving the orbit (15).

Haemangiomas usually produce a radiating lattice-like or web-like trabecular pattern giving the typical "sunburst" appearance on radiographs. This is usually due to initial osteoclastic activity and a secondary osteoblastic remodeling with trabecular bone (16). This feature is not always present in all cases.

Most of the lesions often expand outwards leaving the inner table intact (21, 23) but the lesion in our patient involved both inner and outer tables of the skull with resultant compression of the brain and probably irritation of the underlying meninges (Figure 1 A, B) This, in our consideration contributed to the seizure disorder noted in this patient.

Cavernous hemangiomas may resemble other tumors of the skull, making diagnosis uncertain until surgical excision and histology (24). Such lesions include osteoma, osteosarcoma, aneurismal bone cyst, giant cell tumor, fibrous dysplasia, intraosseous meningioma, metastatic disease, Paget disease, dermoid or epidermoid cyst and acoustic schwannoma

(5, 8, 14, 16, 26).

The current treatment of choice for cranial hemangioma is enbloc surgical resection (3, 13, 15, 16, 18, 19). The removal of a rim of normal bone is recommended to prevent recurrence (13, 19, 22). Cranioplasty with methylmethacrylate yields satisfactory cosmetic results (8, 21), as in our patient. Curettage and radiation have also been used in treating this lesion (25). Gamma-knife has also been used to treat cavernous hemangioma with satisfactory results (17). There is a risk of malignant transformation following radiotherapy (10). Radiotherapy is therefore reserved for unresectable lesions, partially resected tumors and in patients who reject surgical therapy (6, 13, 21, 22).

Anti epileptic drug becomes necessary in any patient like ours who develop seizures and such patient should be followed up till seizure abates and drug discontinued.

Conclusion

Intraosseous calvarial hemangiomas are rare slow-growing tumors with varied clinical features based on location. We report this first case of calvarial haemangioma causing seizure disorder. Surgical enbloc resection with margin of normal bone provides cure and cranioplasty with methylmethacrylate produces satisfactory results.

Acknowledgements

The authors are grateful to Dr. Njideka Okubadejo and Dr. Edamisan Temiye for their critical review of this manuscript and useful suggestions. Dr. Adaeze Igwilo helped with the final preparation of the manuscript.

Correspondence

Okezie Obasi Kanu, MBBS, FWACS
 Neurosurgery Secretariat, Room 219,
 Department of Surgery,
 Lagos University Teaching Hospital
 PMB 12003, Surulere, Lagos State, Nigeria
 e-mail: drkanu@gmail.com
 Telephone: +234 806 891 8462 (Mobile)
 +234 802 300 1347 (Alt Mobile)

References

1. Acosta FL, Jr., Dowd CF, Chin C, Tihan T, Ames CP, Weinstein PR: Current treatment strategies and outcomes in the management of symptomatic vertebral hemangiomas. *Neurosurgery* 58:287-295; discussion 287-295, 2006.
2. Acosta FL, Jr., Sanai N, Chi JH, Dowd CF, Chin C, Tihan T, Chou D, Weinstein PR, Ames CP: Comprehensive management of symptomatic and aggressive vertebral hemangiomas. *Neurosurg Clin N Am* 19:17-29, 2008.
3. Ajja A, Oukacha N, Gazzaz M, Akhaddar A, Elmostarchid B, Kadiri B, Oukabli M, Boucetta M: Cavernous hemangioma of the parietal bone. A case report. *J Neurosurg Sci* 49:159-162; discussion 162, 2005.
4. Bastug D, Ortiz O, Schochet SS: Hemangiomas in the calvaria: imaging findings. *AJR Am J Roentgenol* 164:683-687, 1995.
5. Buhl R, Barth H, Dorner L, Nabavi A, Rohr A, Mehdorn HM: De novo development of intraosseous cavernous hemangioma. *J Clin Neurosci* 14:289-292, 2007.
6. Chuang CC, Jung SM, Yang JT, Chang CN, Pai PC: Intracellar cavernous hemangioma. *J Clin Neurosci* 13:672-675, 2006.
7. Clauser L, Meneghini F, Riga M, Rigo L: Haemangioma of the Zygoma. Report of two cases with a review of the literature. *J Craniomaxillofac Surg* 19:353-358, 1991.
8. Dogan S, Kocacli H, Sahin S, Korfali E, Saraydaroglu O: Large cavernous hemangioma of the frontal bone. *Neurol Med Chir (Tokyo)* 45:264-267, 2005.
9. Dufour H, Fesselet J, Metellus P, Figarella-Branger D, Grisoli F: Cavernous hemangioma of the sphenoid sinus: case report and review of the literature. *Surg Neurol* 55:169-173; discussion 173, 2001.
10. Fredrickson JM, Haight JS, Noyek AM: Radiation-induced carcinoma in a hemangioma. *Otolaryngol Head Neck Surg* 87:584-586, 1979.
11. Gavilan J, Nistal M, Gavilan C, Calvo M: Ossifying hemangioma of the temporal bone. *Arch Otolaryngol Head Neck Surg* 116:965-967, 1990.
12. Haynes R, Sobel DF, Holeman G: Cranial arteriovenous hemangioma in a neonate. *AJNR Am J Neuroradiol* 8:916-918, 1987.
13. Heckl S, Aschoff A, Kunze S: Cavernomas of the skull: review of the literature 1975-2000. *Neurosurg Rev* 25:56-62; discussion 66-67, 2002.
14. Hoffmann DF, Israel J: Intraosseous frontal hemangioma. *Head Neck* 12:160-163, 1990.
15. Hook SR, Font RL, McCrary JA, Harper RL: Intraosseous capillary hemangioma of the frontal bone. *Am J Ophthalmol* 103:824-827, 1987.
16. Khanam H, Lipper MH, Wolff CL, Lopes MB: Calvarial hemangiomas: report of two cases and review of the literature. *Surg Neurol* 55:63-67; discussion 67, 2001.
17. Kida Y, Kobayashi T, Mori Y: Radiosurgery of cavernous hemangiomas in the cavernous sinus. *Surg Neurol* 56:117-122; discussion 122-113, 2001.
18. Kumar NA, Ranganadham P, Bhaskar G, Chowdhury AR: Multiple calvarial cavernous haemangiomas: case report and review of the literature. *Neuroradiology* 38 Suppl 1:S83-85, 1996.
19. Liu JK, Burger PC, Harnsberger HR, Couldwell WT: Primary Intraosseous Skull Base Cavernous Hemangioma: Case Report. *Skull Base* 13:219-228, 2003.
20. McCarthy EF, Frassica FJ: Pathology of bone and joint disorders with clinical and radiographic correlation. Philadelphia, Saunders, 1998.
21. Naama O, Gazzaz M, Akhaddar A, Belhachmi A, Asri A, Elmostarchid B, Elbouzidi A, Kadiri B, Boucetta M: Cavernous hemangioma of the skull: 3 case reports. *Surg Neurol* 70:654-659, 2008.
22. Peterson DL, Murk SE, Story JL: Multifocal cavernous hemangioma of the skull: report of a case and review of the literature. *Neurosurgery* 30:778-781; discussion 782, 1992.
23. Rothstein J, Maisel RH, Miller R, Tubman D: Mixed cavernous and capillary hemangioma of the frontal bone. *Ear Nose Throat J* 64:481-485, 1985.
24. Sarac K, Biliciler B, Vatansever M, Aladag MA, Colak A: Unusual frontal osteoma, mimicking a haemangioma. *Neuroradiology* 38:458-459, 1996.
25. Shibata S, Mori K: Effect of radiation therapy on extracerebral cavernous hemangioma in the middle fossa. Report of three cases. *J Neurosurg* 67:919-922, 1987.
26. Suzuki Y, Ikeda H, Matsumoto K: Neuroradiological features of intraosseous cavernous hemangioma--case report. *Neurol Med Chir (Tokyo)* 41:279-282, 2001.
27. Yoshida D, Sugisaki Y, Shimura T, Teramoto A: Cavernous hemangioma of the skull in a neonate. *Childs Nerv Syst* 15:351-353, 1999.